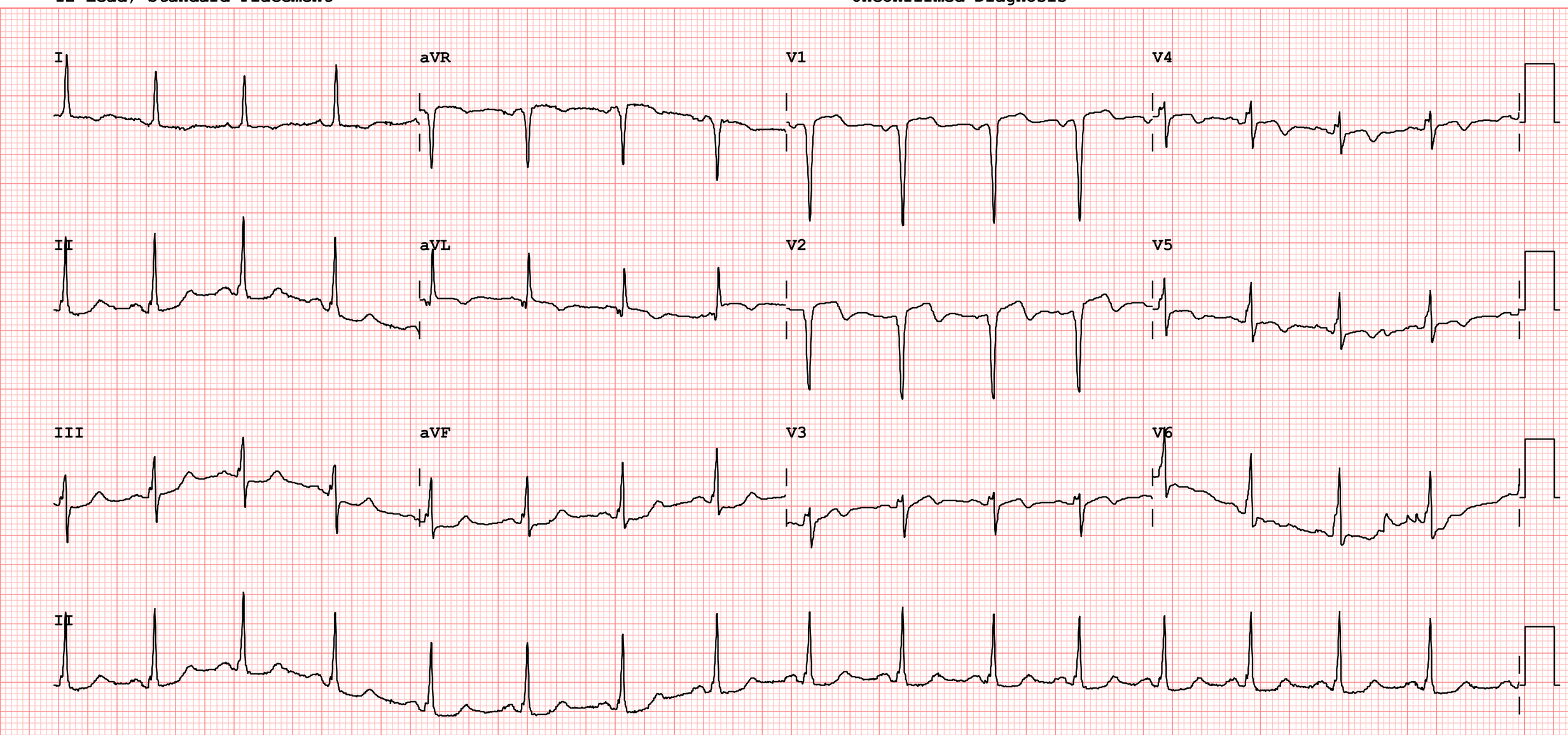
MD HUSAN 18/06/2024 10:57:48

53 Years Male SRINIVASA HEART CENTRE,HNK,WGL.

Rate	96	. SINUS RHYTHM.....normal P axis, V-rate 50- 99
RR	625	. PROBABLE LEFT ATRIAL ENLARGEMENT.....P >50mS, <-0.10mV V1
PR	137	. ANTEROSEPTAL INFARCT, AGE INDETERMINATE.....Q >35mS, T neg, V1-V2
QRSD	93	. BASELINE WANDER IN LEAD(S) V3,V5,V6
QT	345	
QTcB	436	
QTcF	404	
--AXIS--		
P	63	
QRS	39	
T	103	

- ABNORMAL ECG -

12 Lead; Standard Placement Unconfirmed Diagnosis



Device: Speed: 25 mm/sec Limb: 10 mm/mV Chest: 10.0 mm/mV F 60~ 0.15-150 Hz 100B CL P?